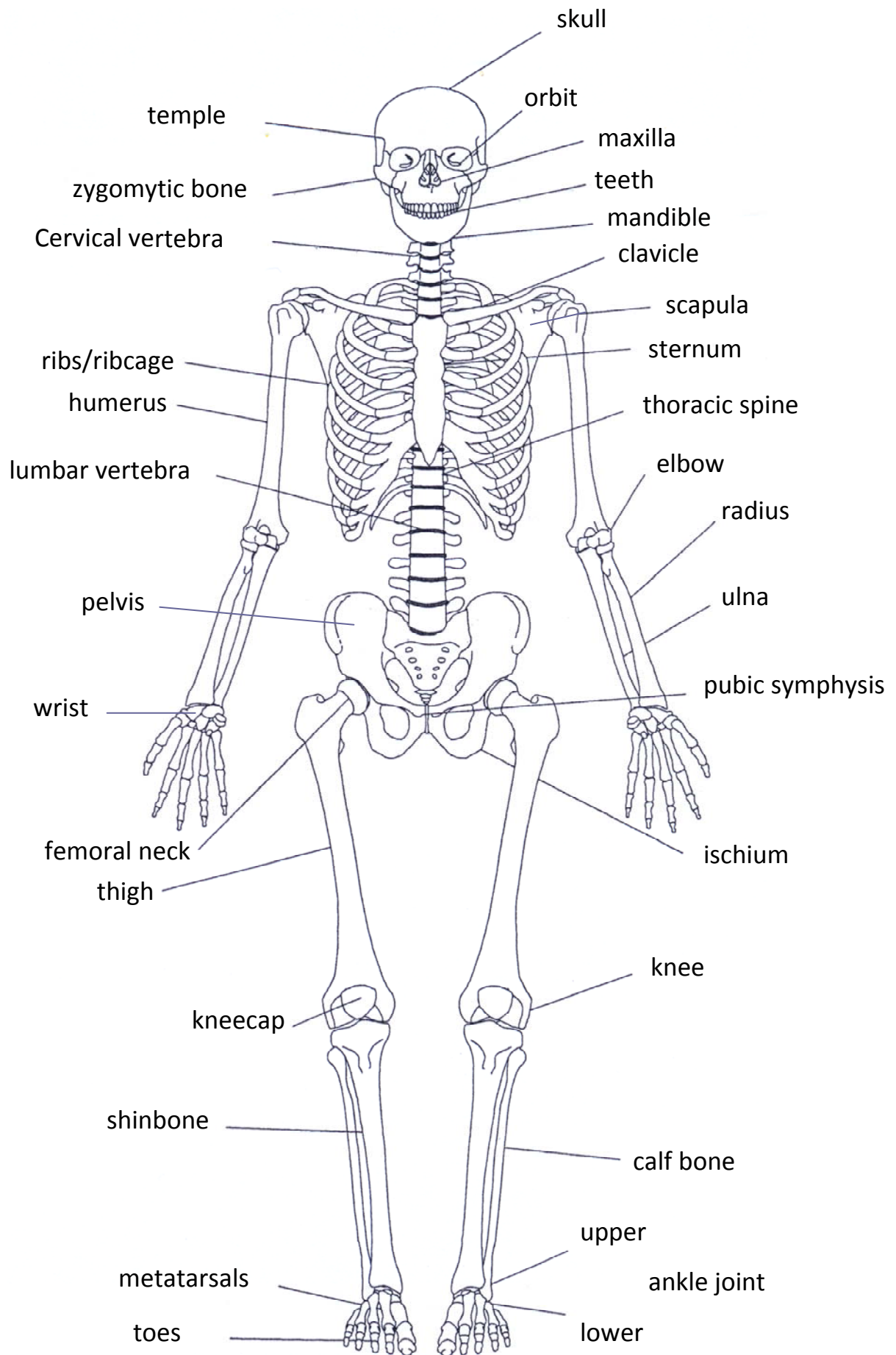
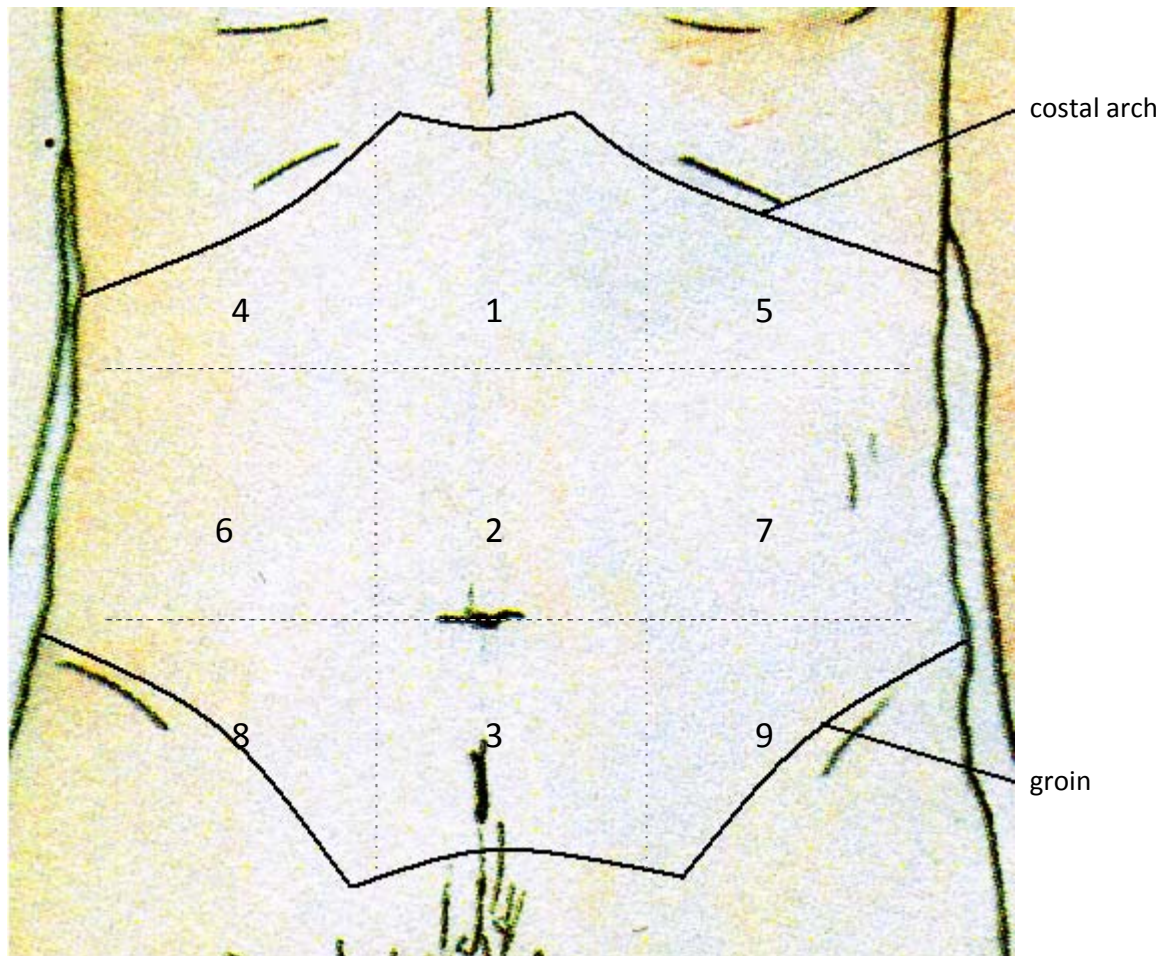
- 1 epigastrium/ upper abdomen
- 2 umbilical/ navel region
- 3 pubic region / lower abdomen
- 4+5 right+left hypochondrium
- 6+7 right+left flank
- 8+9 right+left inguinal region







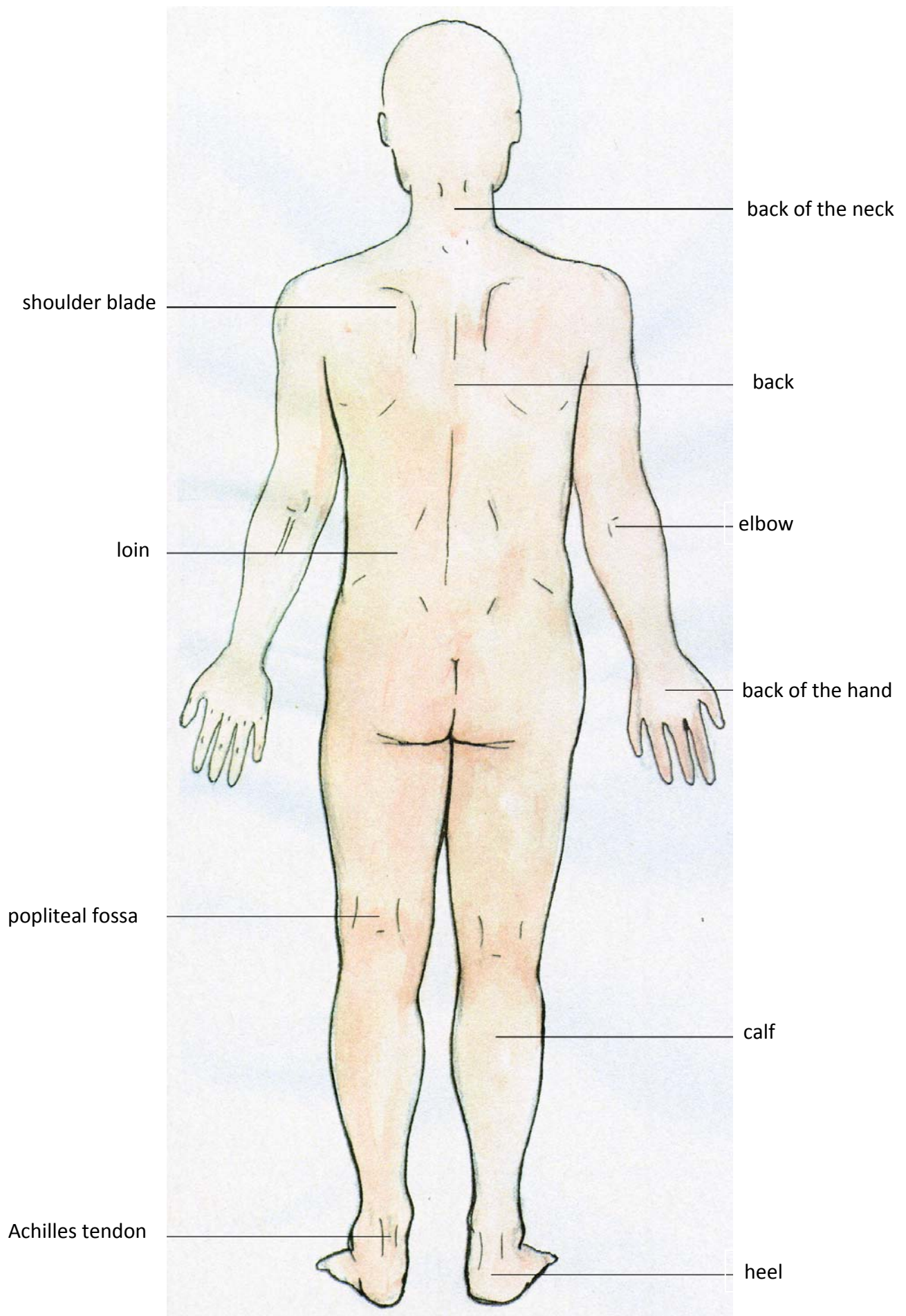

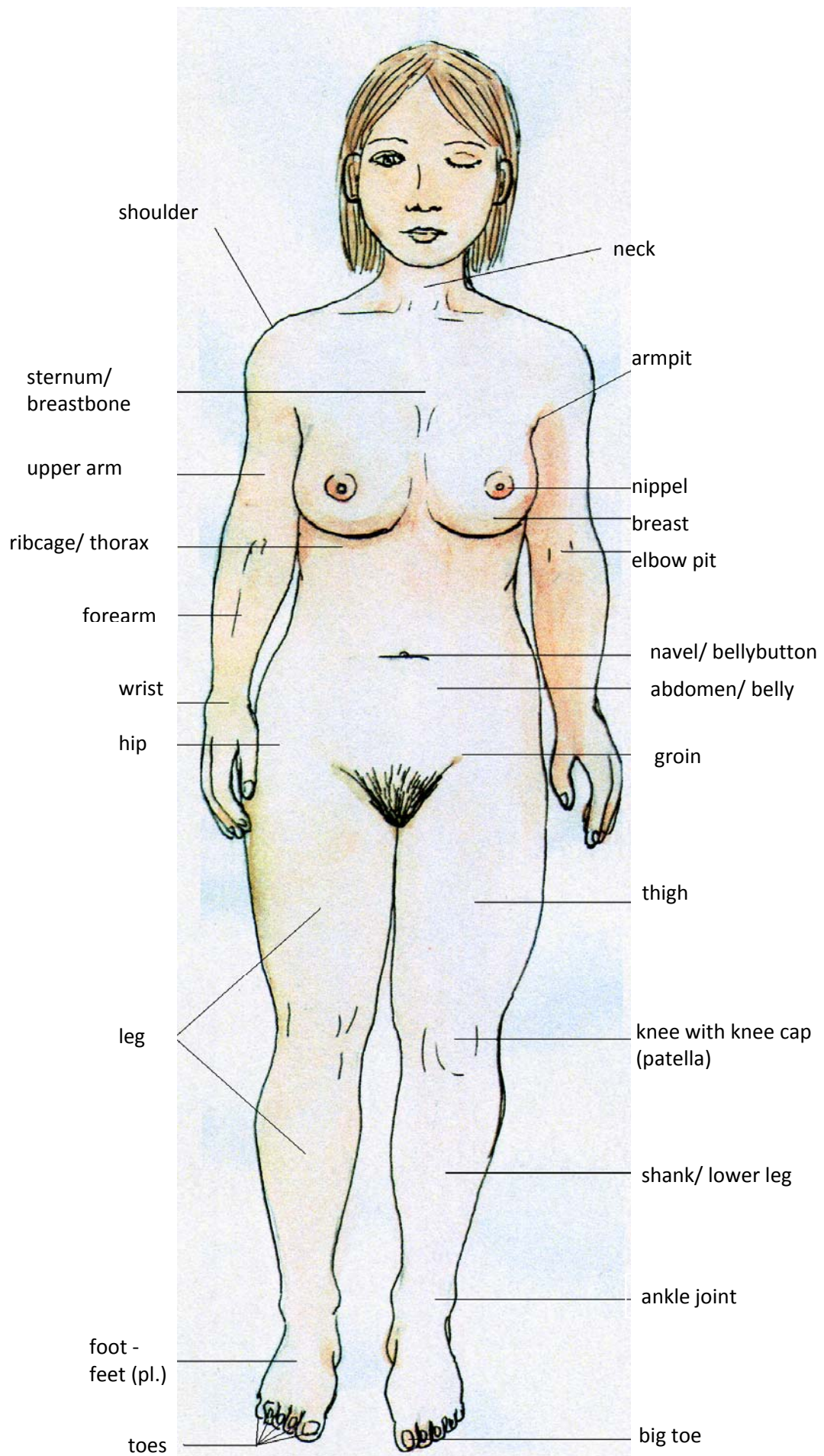

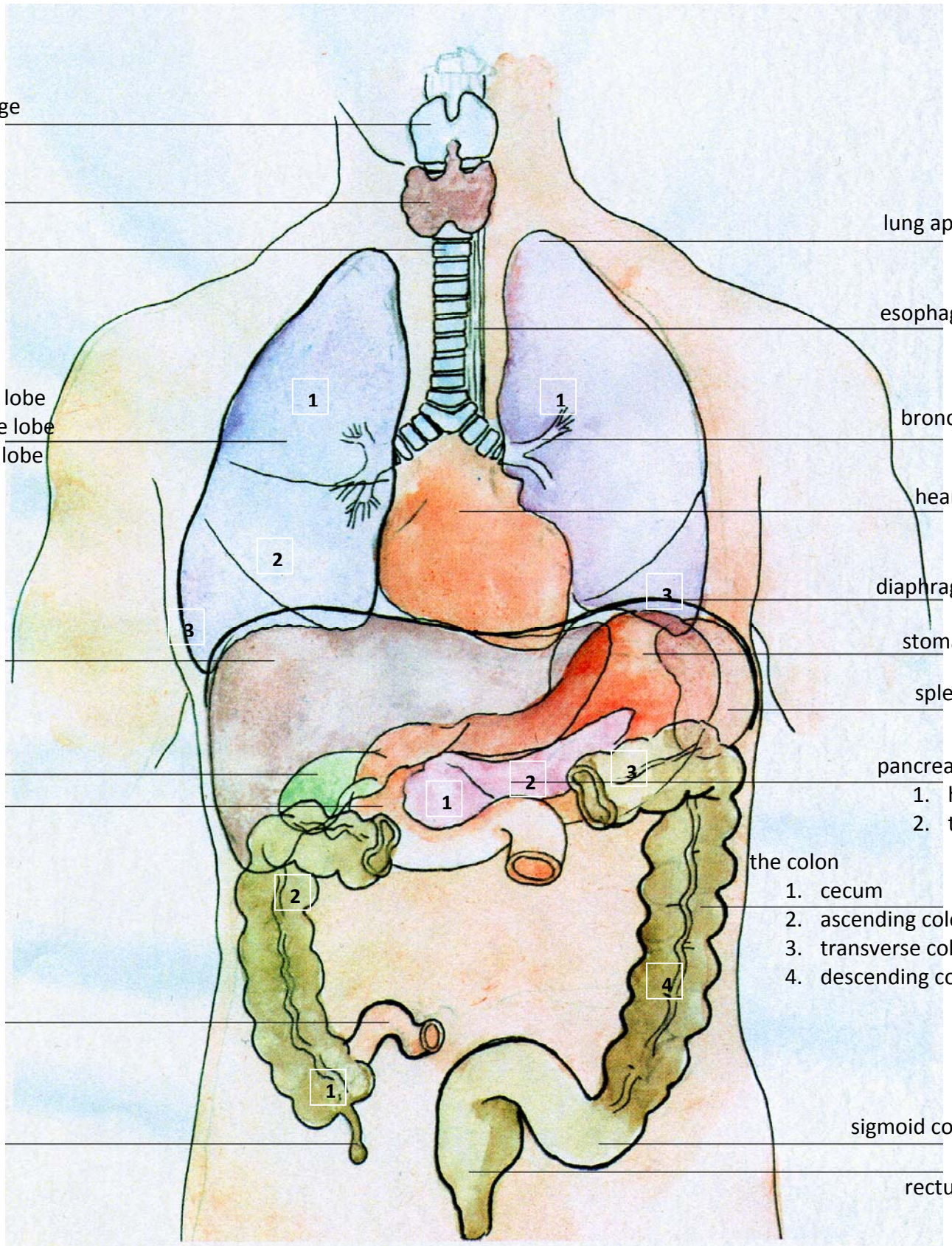

thyroid cartilage

thyroid gland

trachea

the lung

- 1. upper lobe
- 2. middle lobe
- 3. lower lobe

lung apex

esophagus

bronchi

heart

diaphragm

stomach

spleen

pancreas

- 1. head
- 2. tail

the colon

- 1. cecum
- 2. ascending colon
- 3. transverse colon
- 4. descending colon

gall bladder
duodenum

small intestine

appendix

sigmoid colon

rectum



forehead

pupil

iris

cheek

nose

chin

hair

eyebrow

eyelid

ciliary/ eyelashes

ear

the lips

- upper lip

- lower lip





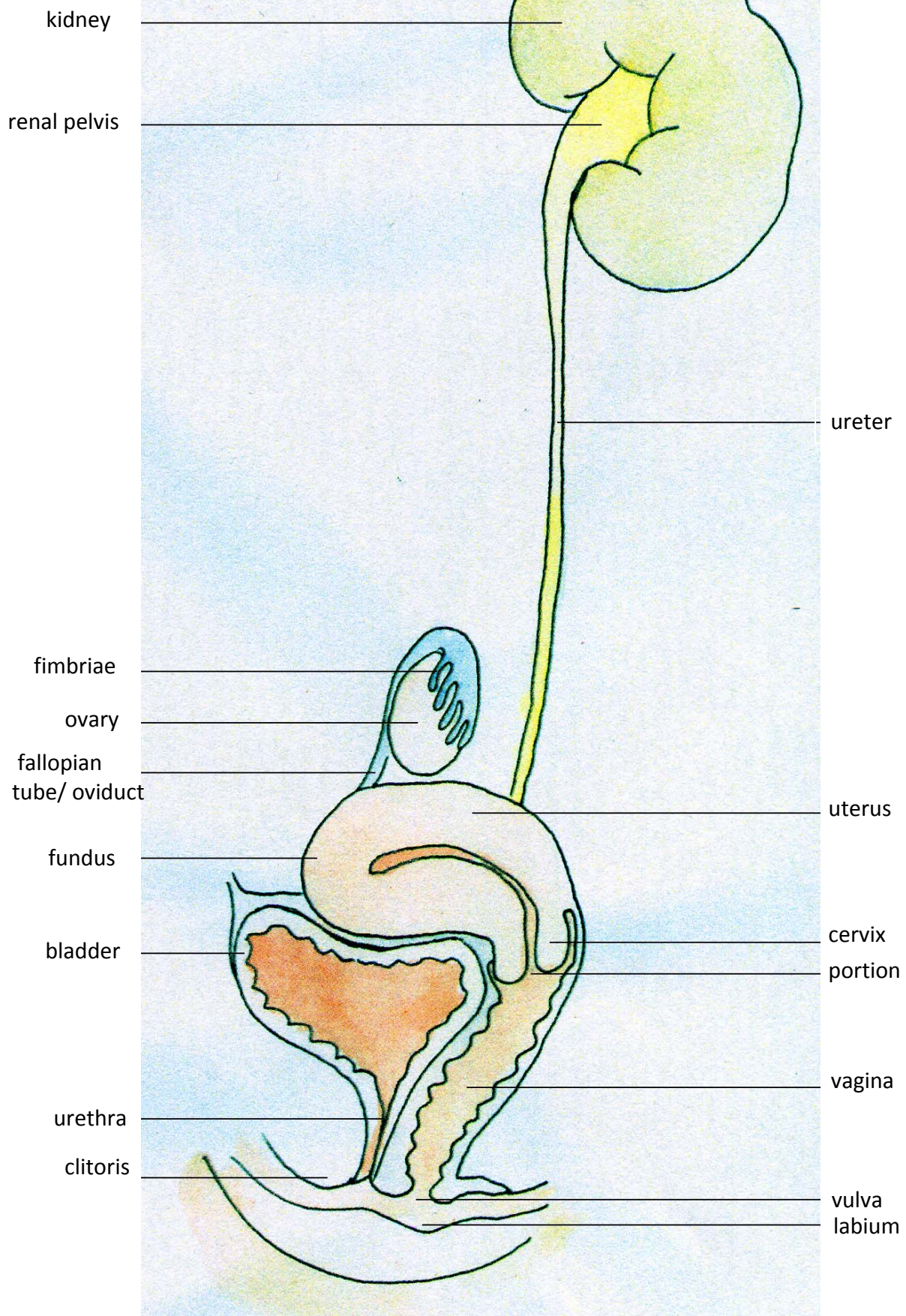

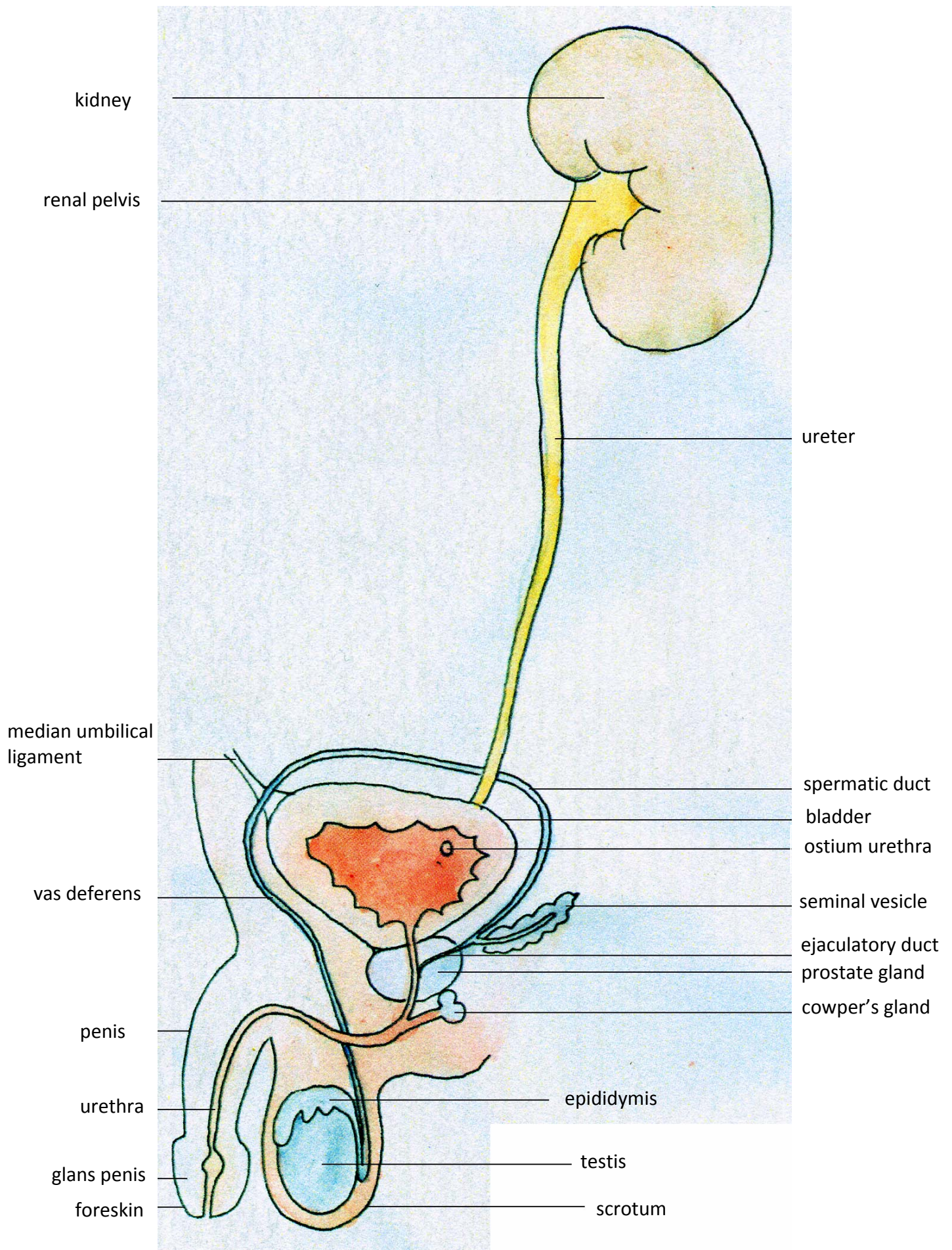

the hand

finger nail

index finger

thumb

middle finger
ring finger

little finger/
pinky

back of the hand

wrist

thumb

the finger
- middle finger
- ring finger
- index finger
- little finger

palm

the heart
(anterior)



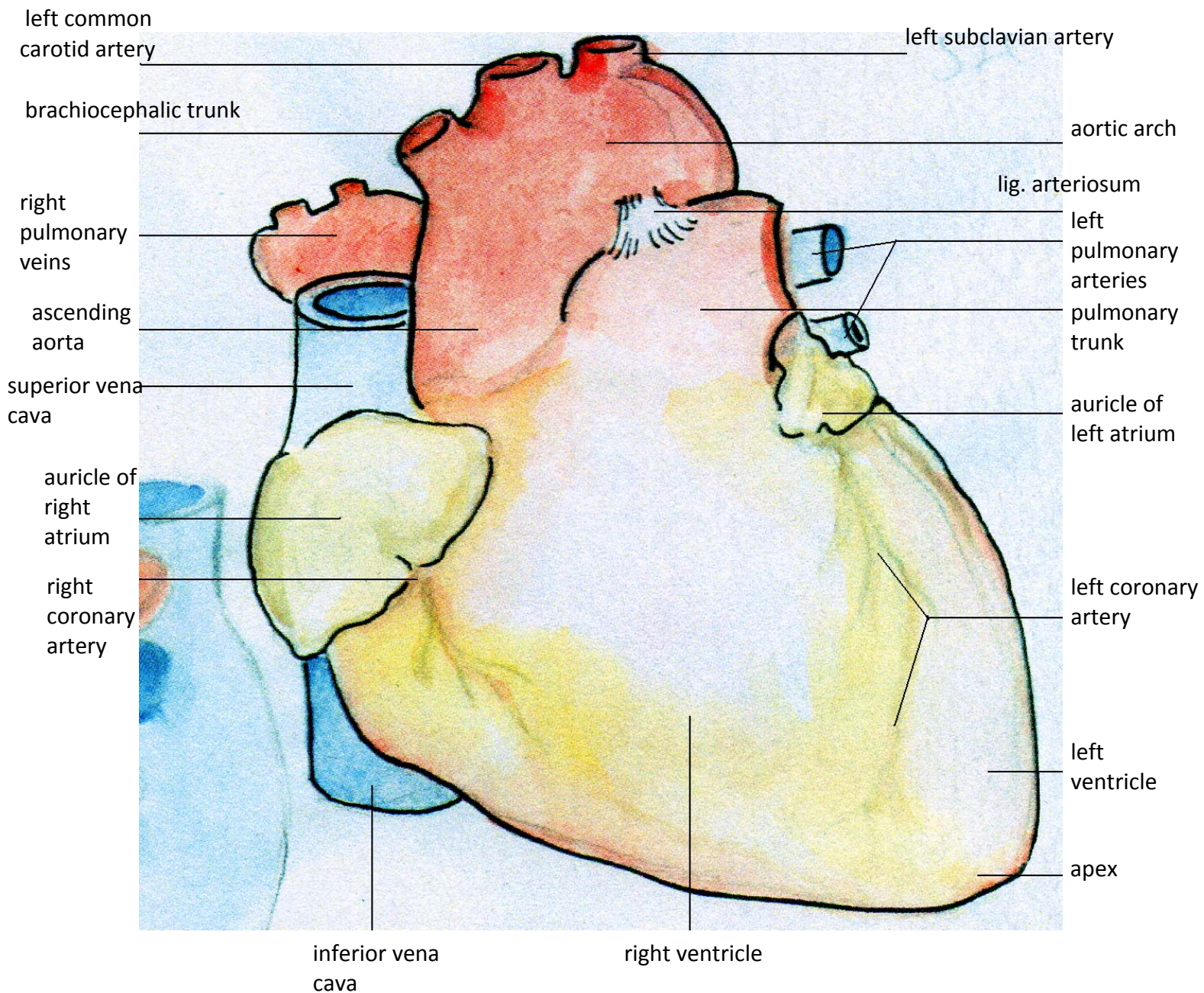

the heart
(caudal)

aortic arch



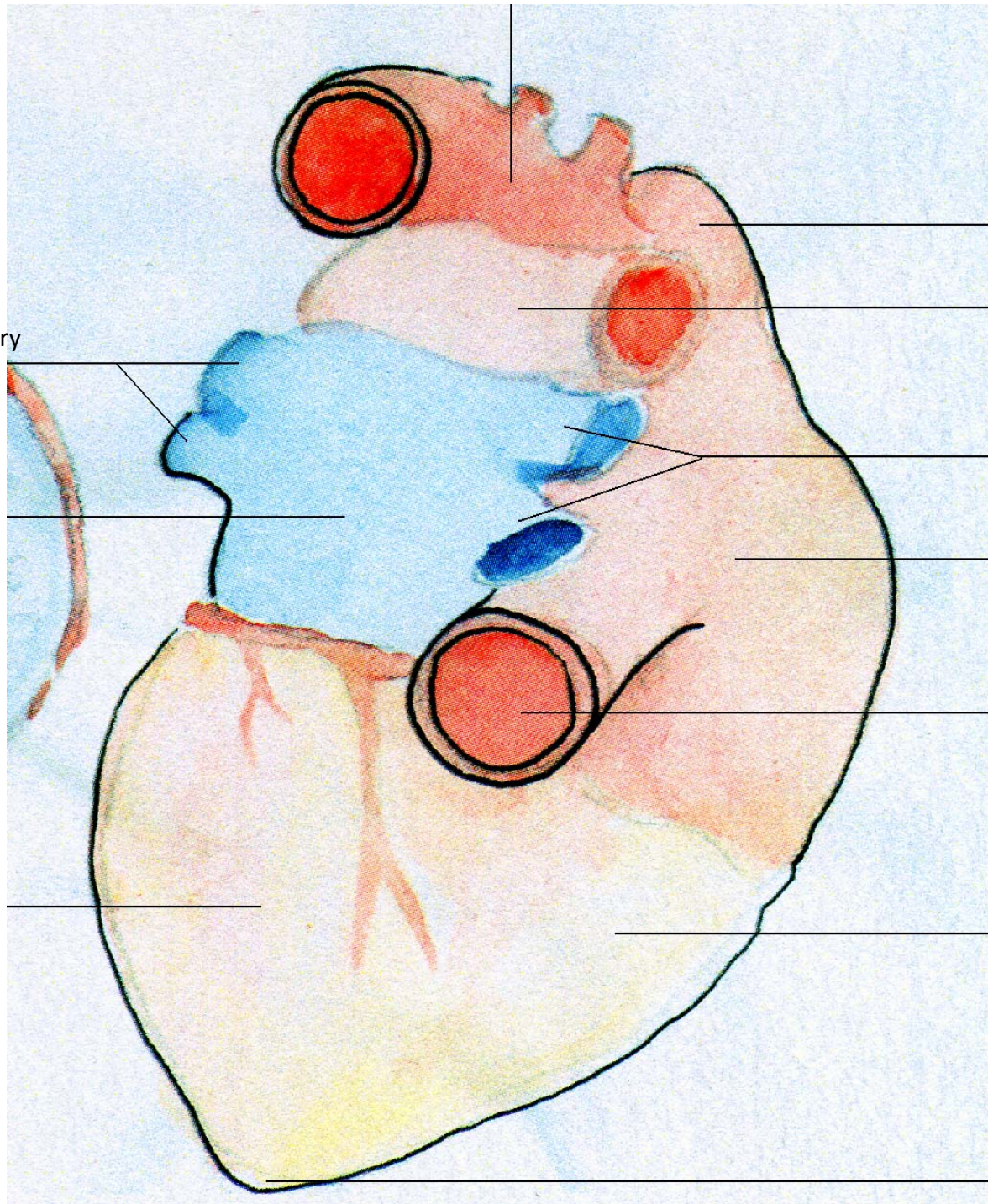

superior vena
cava

left pulmonary
arteries

right pulmonary
veins

right atrium

inferior vena
cava

right ventricle

apex

left pulmonary
veins

left atrium

left ventricle

the heart
(posterior)

left
common
carotid
artery

left
subclavian
artery

left
pulmonary
arteries

left
pulmonary
veins

left atrium

left
ventricle

brachiocephalic trunk

aortic
arch

superior vena
cava

right
pulmonary
arteries

left
pulmonary
veins

right atrium

superior vena
cava

coronary sinus

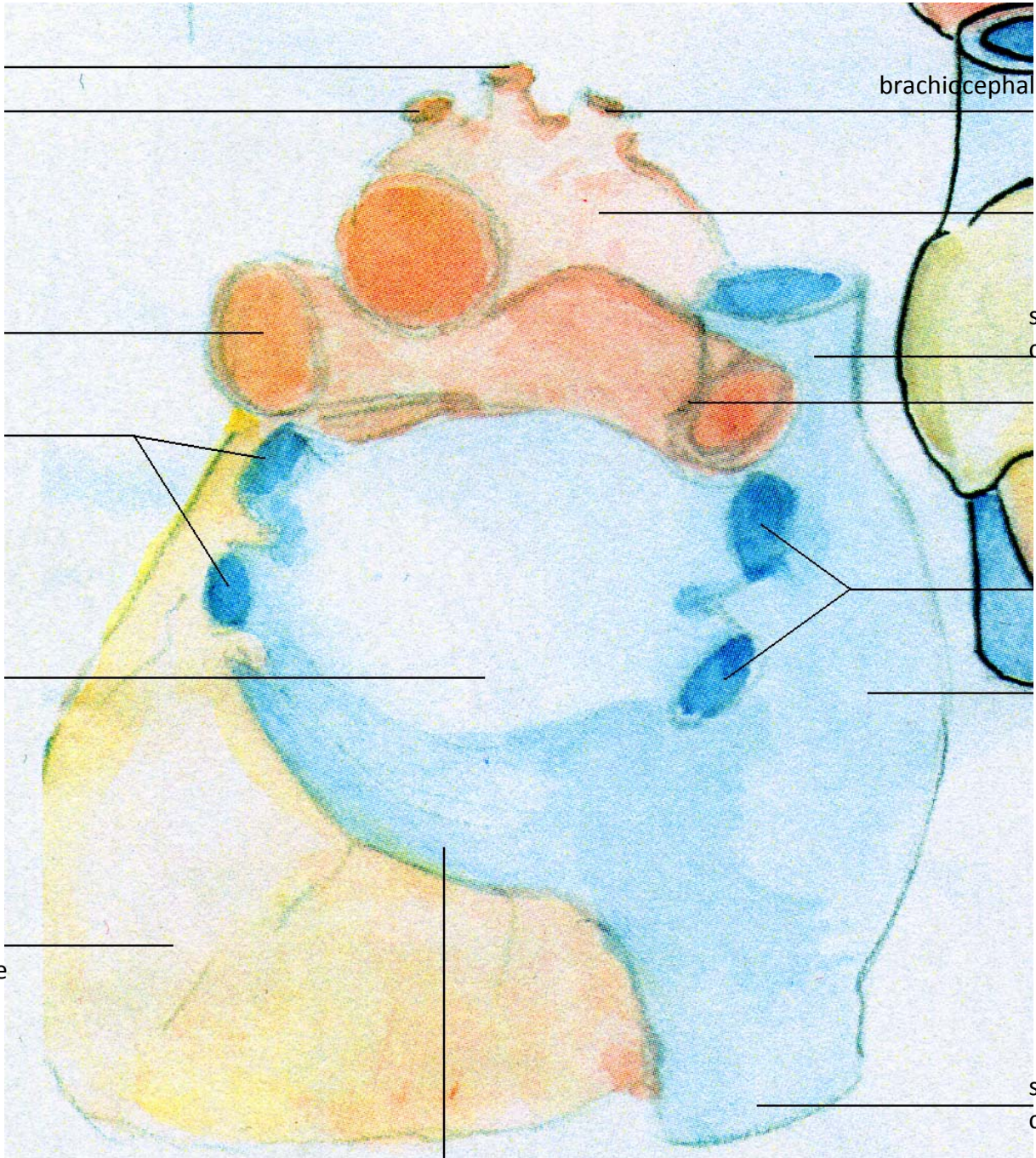

the pulmonary valve

1. Valvula semi-lunaris
anterior
2. Valvula semi-lunaris left
3. Valvula semi-lunaris right

the aortic valve

2. Valvula semi-lunaris left
3. Valvula semi-lunaris right
4. Valvula semi-lunaris
posterior



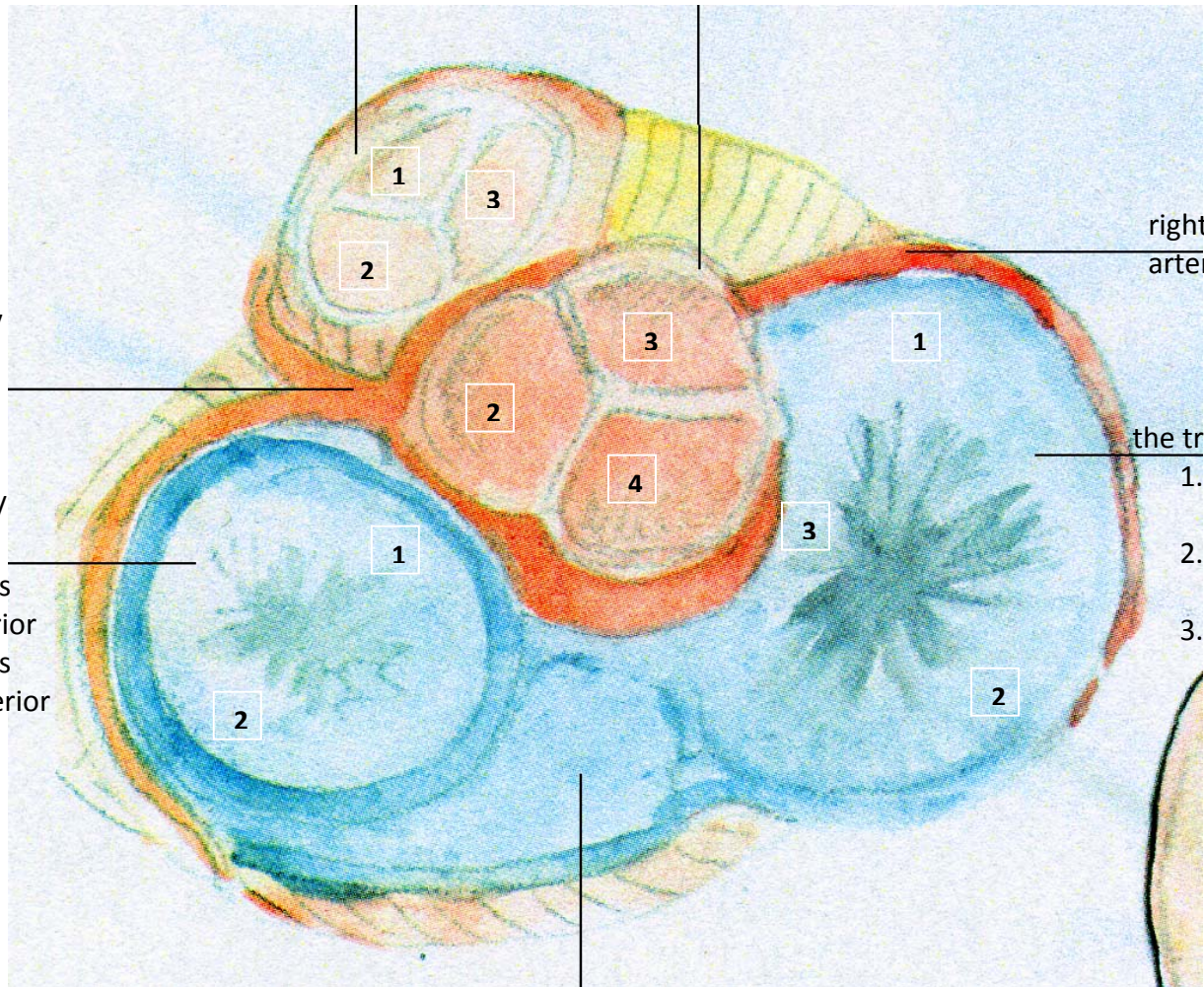

right coronary
artery

the tricuspid valve

1. suspis
anterior
2. suspis
posterior
3. cuspis
septal

left coronary
artery

the bicuspid/
mitral valve

1. cuspis
anterior
2. cuspis
posterior

coronary sinus

